



SMILE N CARE FOUNDATION

"TOGETHER WE CARE, TOGETHER WE SMILE"

REG NO- 2025/4/IV/557
PAN NO- ABLTS3460N
Unique ID: DL/2025/0572597
www.smilencare.org
info@smilencare.org

PATIENT DETAILS



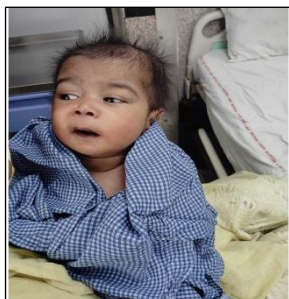

NAME	MASTER AYANSH
FATHER NAME	AWADHESH KUMAR
DATE OF BRITH / AGE	1.6 -YEAR-OLD
SEX	MALE
DISEASE	EYE, EAR AND HOLE IN HEART
HOSPITAL	AIIMS
ADDRESS	GARAKHARA PO: GARKHARA DIST: VARANASI, UTTAR PARDESH-221208
U.H.I.D NO	107531360
DEPARTMENT/ DIAGNOSIS	RADIODIAGNOSIS
EST TREATMENT COST	3,50,000/-

Join us in making a difference! Smile N Care Foundation is reaching out to support underprivileged children in need. Your contribution, big or small, can bring hope and happiness to their lives. Together, let's ensure no child is left behind. Today to be a part of this noble mission.







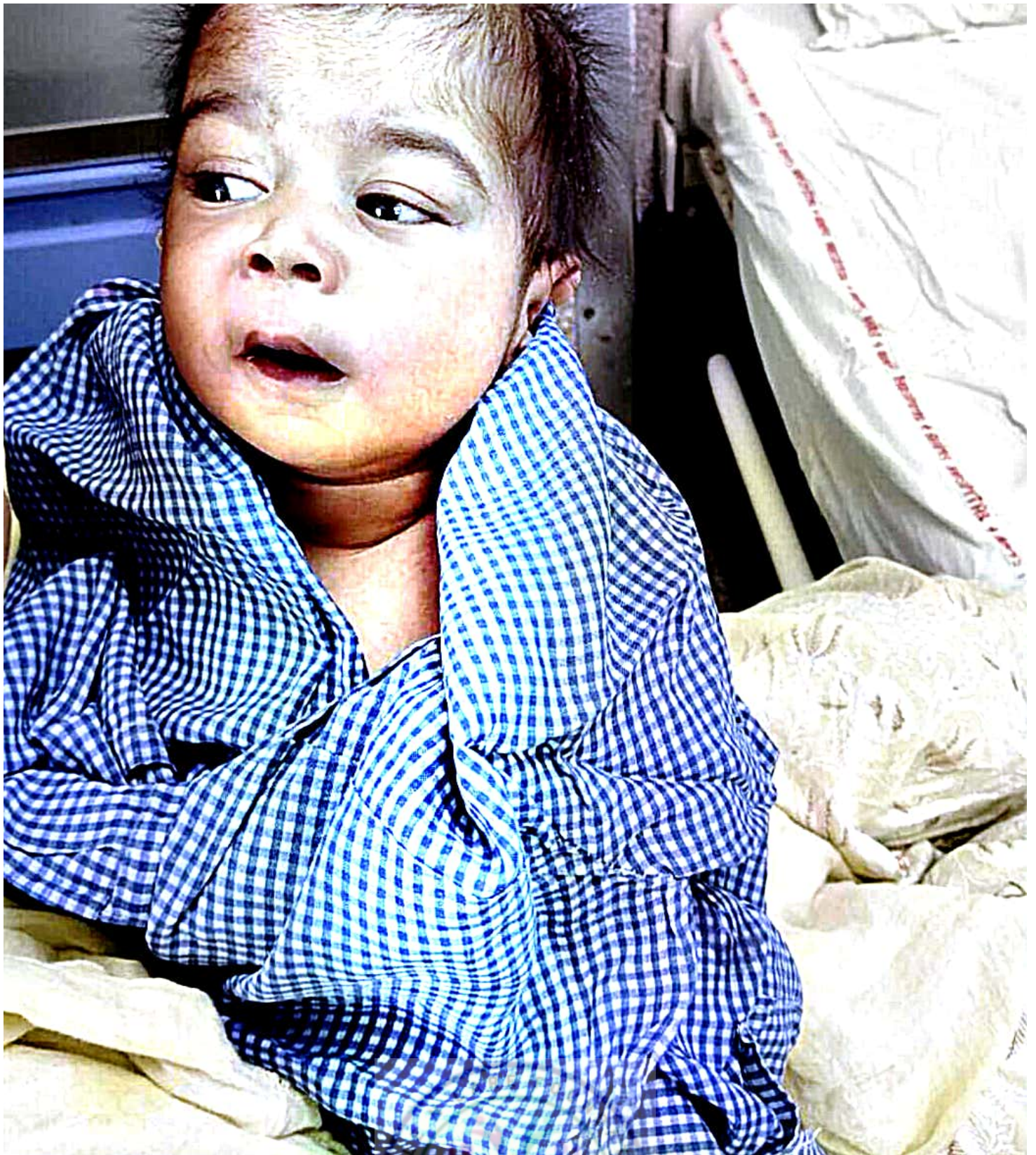

अ० भा० आ० सं० अस्पताल / A.I.I.M.S. HOSPITAL
बहिरंग रोगी विभाग / Out Patient Department



अस्पताल के अंदर धूम्रपान मना है। / SMOKING IS PROHIBITED IN HOSPITAL PREMISES

एकक/Unit
विभाग/Dept



UHID 107531380
Dept No: 20250030015672
अपार्थ / AYANSH

Queue / संख्या
C-217
F66
Unit-II: Paediatric

OPR-6

PNG 1252/25

पंजीकृत सं०/O.P.D. Regn. No.

पता/Address

S/O Awadesh kumar
1Y 4M 28D / M (पुरुष)
UTTAR PRADESH, INDIA

मंगल बुक: Tues Fr (मंगल बुक)



Reporting: 08:17:19
08/09/2025

Follow Up Patient

General Rs 0

GIC 1082/25
FNM UND

निदान/Diagnosis

GDD / Microcephaly / cchd / Chr 17p12 duplication

दिनांक/Date

उपचार/Treatment

Mollin 2w/les pregnant

2:14

Asbent

Flup

GDD / Microcephaly & cyanotic CHD (post OP)
(long segment PA
large malaligned PMVSD)

WEE: Chr17:g.C?_14206&10)-(15555364-?)dup
1384 Kb Het duplication, likely pathogenic
17p12 duplication

Unres:

- GDD - No neck holding.

- No w/o sy

- No monosyllables

- Hypotonia (+)

- Cardiac ab (+)

- eye ab (+) - (+)? PHPV, (+) pigment nothing (+).

BERA - No wave
@ 70, 90 dBHL

MRI Brain -
P. HIE sequelae.

Clinical
photos

Full Hand. Post
Usually
inherited from

wild sym/ asymp parent

CLEAN AND GREEN AIIMS / एम्स का यही संकल्प, स्वच्छता से काया कल्प

अंगदान जीवन का बहुमूल्य उपहार / ORGAN DONATION - A GIFT OF LIFE

O.R.B.O., AIIMS, 26588360, 26593444, www.orbo.org Helpline - 1060 (24 hrs service)

variable findings



my Hospital
meraaspatal.nhp.gov.in

11 / UC / 456 / 25

व० रो० वि० कार्ड
O.P.D. Card

डा० र
अ० भा
Dr. Ra
A.I.I.M



UHID: 108412946
ABHA
Ayush_4112024
Dept No 20250050073843

यू०एम०
UHID

Sr. Awadesh Kumar
1Y 2M - 4D / M पुरुष
JILI GAUR MADHUKARSHAHPUR UTTAR
PRDESH INDIA
General Rs 0

दृष्टि

अनुभाग व दिन
on and Day II
र व शनिवार
lay & Saturday

कमरा नंबर
Cabin No.

Nam New Patient

पता
Address

दिनांक
DATE

निदान
DIAGNOSIS

उपचार Treatment

Handwritten notes in Hindi and English, including:
- Normal vision
- Large VSB
- Molar c/o eye contact
- not drach
- 10%
- 1/2

कृपया इस कार्ड को सुरक्षित रखें तथा अस्पताल में दिखाने के समय हर वक्त साथ लायें।

Kindly keep this Card safely and bring it on your follow-up visits.

- धूम्रपान निषेध 1. No Smoking
- कूड़ा कर्कट केवल कूड़ेदान में ही डालें 2. Use Dustbin
- थूकिये नहीं 3. No Spitting





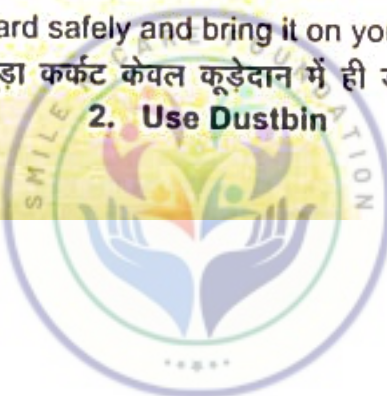

अ० भा० आ० सं० अस्पताल / A.I.I.M.S. HOSPITAL
बहिरंग रोगी विभाग / Out Patient Department



अस्पताल के अन्दर धूम्रपान मना है। / SMOKING IS PROHIBITED IN HOSPITAL PREMISES

रोगी
एक
विष

नाक कान गला विभाग
UHID: 107531360



Dept No: 20250090021859

अपवा / AYANSH

S/O Awadesh kumar
1Y SM OD / M (पुरुष)
UTTAR PRADESH, INDIA

Follow Up Patient

General Rs. 0

कमरा / Room
A-841
Queue /
संख्या F14
Unit-III, ENT,

OPR-6

रोगी पंजीकृत सं० / O.P.D. Regn. No.

आयु
Age

पता / Address

रोग गुरु



Reporting: 08 00 50
11/09/2025

निदान / Diagnosis

दिनांक / Date

उपचार / Treatment

CR

Do- GDD T CHD T J D / POU BTment (JDUJ)

BERP - Nodules of Zolal/only E. coli multiresistant Pseudomonas M.

M. M. Ref. 11/09/2025

Chlorine granules 10 gram

Phagocytes Chylous

11/09/2025 (31)

To continue hearing aid (8025)

breath Therapy - 60/10

RUBS FU - 60/10

Dr. J. K. Singh

शरीरमाद्यं खलु धर्मसाधनम्



CLEAN AND GREEN AIIMS / एम्स का यही संकल्प, स्वच्छता से काया कल्प

अंगदान-जीवन का बहुमूल्य उपहार / ORGAN DONATION - A GIFT OF LIFE

O.R.B.O., AIIMS, 26588360, 26593444, www.orbo.org Helpline - 1060 (24 hrs service)





अ० भा० आ० सं० अस्पताल / A.I.I.M.S. HOSPITAL
बहिरंग रोगी विभाग / Out Patient Department



UHID 107531380

Queue /
संख्या

C-210
F54

ADMITTED IN HOSPITAL PREMISES

Dept No: 20250030015672

Unit-II: Paediatric

OPR-6

नाम / AYANSH

S/O Awadesh kumar
1Y 4M 28D / M (पुरुष)
UTTAR PRADESH INDIA

Follow Up Patient

General Rs 0

भारत, बुध, TUE, FRI (भारत, बुध)



Reporting: 08 16 43
08/08/2025

होमिओ पंजीकृत सं०/O.P.D. Regn. No.

आयु
Age

पता/Address

निदान/Diagnosis

दिनांक/Date

उपचार/Treatment

(8)

6-3/12

TOF : hyfloplast Pt. small PDP

2 slc hearting low

↓
Hearting and trial planned

Referred for IQ/SQ evaluation

215(B) THF

child physio logist for SQ/DQ evaluation

↓ Genetic follow up for syndrome cause

Dr. SHUBHA S. N.
Senior Resident (AM)
Child Neurology Division
Department of Pediatrics

शरीरमाहा स्वतु धर्मसाधनम्



CLEAN AND GREEN AIIMS / एम्स का यही संकल्प, स्वच्छता से काया कल्प

अंगदान-जीवन का बहुमूल्य उपहार / ORGAN DONATION - A GIFT OF LIFE

O.R.B.O., AIIMS, 26588360, 26593444, www.orbo.org Helpline - 1060 (24 hrs service)



DEPARTMENT OF CARDIOTHORACIC AND VASCULAR SURGERY

AIIMS, ANSARI NAGAR, NEW DELHI-110029

DISCHARGE SUMMARY

107531360

UNID NO.: 107531360
AGE: 11 YEARS - 11 months
BLOOD GROUP: A+VE
DATE OF ADMISSION: 23/3/2025

CR NO: C-055302-25
SEX: MALE
WEIGHT: 4.75 KG
DATE OF SURGERY: 1/4/2025

NAME: AYANSH
S/O: AWADESH KUMAR
DATE OF DISCHARGE: 20/4/25

ADDRESS: GAREKHARA SINDHORA VARANASI, UP

FACULTY NAME: DR. PRADEEP R.

SENIOR RESIDENT: DR. ANJALI

DIAGNOSIS:

CCHD/DEC OP/LARGE MALALIGNED PM VSD/LONG SEGMENT PULMONARY ATRESIA/RESTVALVES NL/NL BV FN/EF :70%/NSR/CONFLUENT PA/PDA WITH LPA END STENOSIS/NO SIGNIFICANT APC.

ECHO: 12/5/24 DR. SK GUPTA

MV-NL, TV-NL PV: ATRESIA + AOV-NL, AORTIC ANNULUS: 14 MM

AO/LAES-15/17

LVES/IVSED-11/15

LVED-18 EF=70%

PWLVED: 5

IVS MOION FLAT, PFO. BD SHUNTING

ALL CHAMBERS: NL

PERICARDIUM: NL

SS-LC NL PVD NL SVD

AV-VA CC, NL AV VALVES

LARGE 10 MM MALALIGNED PERIMEMBRANOUS BD SHUNT VSD AO OVERRIDE 50%, BIVEN MILD HYPERTROPHY,

NL BIVEN FN, LONG SEGMENT PULMONARY ATRESIA, CONFLUENT SMALL PA, LPA: 2MM, RPA: 4 MM

3 MM PDA LEFT TO RIGHT FLOW UNDER OF ARCH CONFLUENCE

LT ARCH, NO COA, NO CLOT, VEG, PE

CTA FOR CHD

FINDINGS:

Patient Name: Baby Poonam

Patient ID: 5699920

Age / Sex: 11/04/2024 / M

Procedure: CR CT Cardiac- Pediatric

Exam Date: 30/05/2024

Reported By: Dr. Dr. Aprateem Mukherjee

CT ANGIOGRAPHY

FINDINGS

Abdominal situs: Solitus; Bronchial situs: Solitus; Atrial situs: Solitus; Cardiac position: Levocardia

Systemic Veins: Normal drainage

Pulmonary Veins: Normal drainage

Veno-atrial connections: Concordant

Atria: ASD +, Dilated RA.

Atrioventricular connections: Concordant.

Ventricles: Subaortic VSD with aortic override.

Ventriculo-arterial connections: Concordant.

Aorta: Left sided aortic arch with normal branching pattern.

Pulmonary artery: Pulmonary atresia. Confluent PAs.

RPA: 4.5mm; LPA: 4.3mm; DTA: 6.2 mm

PDA: Present with LPA end stenosis.

Coronaries: Arising from separate PA facing sinuses.

Lung parenchyma and mediastinum: Unremarkable.

No significant aorto-pulmonary collaterals.

Impression:

TGF. Pulmonary atresia. Confluent PAs.

PDA with LPA end stenosis

No significant aorto-pulmonary collaterals.



हृदय वक्ष एवं तंत्रिका विज्ञान केंद्र
बो रो रो वि
अ० भा० आ० सं०, नई दिल्ली-110029
Cardiothoracic & Neurosciences Centre, O.P.D.
A.I.I.M.S., New Delhi-110029

विषय/Date: 107531360 / 12/5/22

विभाग/Deptt: C

नाम/Name: Ayansh

उम्र/Age: 11 months

पुंर/पुर्गी/पत्नी/SD/W: Ayansh Kumar Singh

लिंग/Sex: M

विशेष/Remarks: 107531360

निदान/Diagnosis: 9807029522

Adv: J. Eosin 10mg
- 7 Eosin 0.2mg
- Eosin 0.2mg
- no fluid removal
the after used 1000

• Thacker Correlation
• Song 100

Pl Emorys (ultrason)

Dr. Arun Kumar Singh

Please share your feedback to improve our hospital on the Website link: meraaspatal.nhp.gov.in

हृदय वक्ष एवं तंत्रिका विज्ञान केंद्र
बो रो रो वि
अ० भा० आ० सं०, नई दिल्ली-110029
Cardiothoracic & Neurosciences Centre, O.P.D.
A.I.I.M.S., New Delhi-110029

विषय/Date: 107531360 / 12/5/22

विभाग/Deptt: C

नाम/Name: Ayansh

उम्र/Age: 11 months

पुंर/पुर्गी/पत्नी/SD/W: Ayansh Kumar Singh

लिंग/Sex: M

विशेष/Remarks: 107531360

निदान/Diagnosis: 9807029522

Adv: J. Eosin 10mg
- 7 Eosin 0.2mg
- Eosin 0.2mg
- no fluid removal
the after used 1000

• Thacker Correlation
• Song 100

Pl Emorys (ultrason)

Dr. Arun Kumar Singh

Please share your feedback to improve our hospital on the Website link: meraaspatal.nhp.gov.in

हृदय वक्ष एवं तंत्रिका विज्ञान केंद्र
बो रो रो वि
अ० भा० आ० सं०, नई दिल्ली-110029
Cardiothoracic & Neurosciences Centre, O.P.D.
A.I.I.M.S., New Delhi-110029

विषय/Date: 107531360 / 12/5/22

विभाग/Deptt: C

नाम/Name: Ayansh

उम्र/Age: 11 months

पुंर/पुर्गी/पत्नी/SD/W: Ayansh Kumar Singh

लिंग/Sex: M

विशेष/Remarks: 107531360

निदान/Diagnosis: 9807029522

Adv: J. Eosin 10mg
- 7 Eosin 0.2mg
- Eosin 0.2mg
- no fluid removal
the after used 1000

• Thacker Correlation
• Song 100

Pl Emorys (ultrason)

Dr. Arun Kumar Singh

Please share your feedback to improve our hospital on the Website link: meraaspatal.nhp.gov.in

हृदय वक्ष एवं तंत्रिका विज्ञान केंद्र
बो रो रो वि
अ० भा० आ० सं०, नई दिल्ली-110029
Cardiothoracic & Neurosciences Centre, O.P.D.
A.I.I.M.S., New Delhi-110029

विषय/Date: 107531360 / 12/5/22

विभाग/Deptt: C

नाम/Name: Ayansh

उम्र/Age: 11 months

पुंर/पुर्गी/पत्नी/SD/W: Ayansh Kumar Singh

लिंग/Sex: M

विशेष/Remarks: 107531360

निदान/Diagnosis: 9807029522

Adv: J. Eosin 10mg
- 7 Eosin 0.2mg
- Eosin 0.2mg
- no fluid removal
the after used 1000

• Thacker Correlation
• Song 100

Pl Emorys (ultrason)

Dr. Arun Kumar Singh

Please share your feedback to improve our hospital on the Website link: meraaspatal.nhp.gov.in





अ. भा. आ. सं. अस्पताल / A.I.I.M.S. HOSPITAL
बहिरंग रोगी विभाग / Out Patient Department
अस्पताल के अन्दर धूम्रपान मना है। / SMOKING IS PROHIBITED IN HOSPITAL PREMISES

OPR-6

Genetic OPD.

बाल चिकित्सा विभाग
UNID: 107531380
ABHA:
ayanah_4112024@abha
Dept No: 20250030015672
अयान / AYANAH

कमरा / Room
C-217
Queue /
संख्या N10
Unit-II, Paediatric

मे.वि. पंजीकृत नं. / O.P.D. Regn. No.

S/O Anandesh Kumar
1Y 2M 20 / M (पुरुष)
Gandharva Gandharva Varanasi, UTTAR
PRADESH
New Patient General Rs 0



आयु Age	पता / Address
	G-1082/25 FNM UNV

निदान / Diagnosis GDD & microcephaly & CHD (post op)

दिनांक / Date

उपचार / Treatment

DOB - 11/4/2024

214
wt - 4.7 kg (-5.9)
ht - 62 cm (-6.5)
HC - 40.5 cm
(-4.69)

Birch
FT/MD 3.5 kg
Delay CIAB / no Nieuw Gray

Development

Gm - no neck holding.
Fm - palmar grasp.
Language - Cooing (+)
Social - No social smile
- No fixing & following
- Turns towards sounds

GDD & ? motor difficulty.

Family



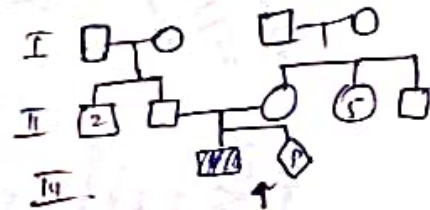

OME

→ Roving eye movements (+)
→ No fixing & following
→ No 2° deviation yet
→ Cyanosis (+) clubbing (+).
→ 9 micropenis.
→ No polydactyly.



मानव संसाधन विभाग
अस्पताल

CLEAN AND GREEN AIIMS / एम्स का यही संकल्प, स्वच्छता से काया कल्प
अंगदान - जीवन का बहुमूल्य उपहार / ORGAN DONATION - A GIFT OF LIFE
O.R.B.O., AIIMS, 26588360, 26593444, www.orbo.org Helpline - 1060 (24 hrs service)

मेरा अस्पताल
Mera Hospital
meraaspatal.nhp.gov.in



अ० भा० आ० सं० अस्पताल / A.I.I.M.S. HOSPITAL
बहिरंग रोगी विभाग / Out Patient Department



बाल चिकित्सा विभाग
UMID: 107531360

कक्ष / Room C-217
Queue / संख्या F61
Unit-II, Paediatric.

PROHIBITED IN HOSPITAL PREMISES

OPR-6



Dept No: 20250030015672

अवस्था / AYANSH

S/O Awadesh kumar
1Y 5M 1D / MA (पुरुष)
UTTAR PRADESH, INDIA

भगत शुक्र, Tues.Fri (भगत, शुक्र)



Reporting: 08/31/27
12/08/2023

General Rs 0

Follow Up Patient

रोगी सं. / पंजीकृत सं. / O.P.D. Regn. No.

आयु
Age

पता / Address

Gc 1082/25 FNM CMC.

निदान / Diagnosis

frail Child 2 17/12 diag. - GDD
b12 defic

दिनांक / Date

उपचार / Treatment

mod. S/P 3x (BT shunt)

29

FNT plan -> HA trial
?? CI

LH12092502226 107531360



AYANSH

Sent from PAC for clearance

fresh issues

Have come 2 Cerebral brain + inner ears
kept for Gc disc.

(Provisional rep: S/P demyelination)

Mother is currently preg? 10w: ~22wks

Details on mother's card.

LC1209253025 107531360



AYANSH

LC1209253025 107531360



AYANSH

ref for Gc disc.

- Gc rlv
- Rlv in Gc 2 CEC, RFT, LFT, TFT, Vit D1 -> Smart hb (B1)
- PRN, B12, folate
- Continue Aspirin as adv. by P. Cardio
- fuv 2 P cardio, CTS team as adv.

Rv
S. Chandra



CLEAN AND GREEN AIIMS / एम्स का यही संकल्प, स्वच्छता से काया कल्प
अंगदान जीवन का बहुमूल्य उपहार / ORGAN DONATION - A GIFT OF LIFE
O.R.B.O., AIIMS, 26588360, 26593444, www.orbo.org Helpline - 1060 (24 hrs service)



विकिरण नैदानिक विभाग
अ०भा०आ०सं०, नई दिल्ली-110029
DEPARTMENT OF RADIODIAGNOSIS
A.I.I.M.S., NEW DELHI - 110029

ULTRASOUND/COMPUTED TOMOGRAPHY REQUISITION FORM

Name : Ayush Age / Sex : 1.2 yr / m Ref. Deptt. / Unit : Date : 13/6/25
Indoor (Bed No.) / Outdoor / Casualty : OPD No. / UHID No. : 107571360 LMP :

Examination Required :

Ultrasound Doppler (Arterial / Venous) Interventional Procedure
CT HRCT Dual Phase CT CT Angiography

Clinical History and Examination :

Uter Rupt.

Clinical / Working Diagnosis : ? GAD T microcephaly 2 seizures.

Any Previous Studies (Please provide No. if available) :
Blood Urea / Serum Creatinine (for CT patients only) :
Any h/o allergy or asthma :

Signature of Referring Physician / Date :

Consent :

I hereby given consent for the performance of any diagnostic or therapeutic radiological procedure with or without the use of contrast injection and / or sedation. The associated complications and risks have been explained to me.

Signature of Patient / Date :

16/11/26

BV-12

Dashrath

US / CT Number :

No. of Films used :

Signature of Radiographer / Date :



दिनांक - Date

उपचार - Treatment

(97) (1) VSC for CRT - 0.9mm

(123) VEP <

(7) # Need close registration to evaluate for cause of Nucleus

19/8/20
123 9:30 AM

Mo E reports for
Dr Vimala / Dr Noor
D

Dr. Vimala / Dr. Noor
Dr. R.D. Datta / Dr. R.D. Datta

नेत्र ईश्वरीय सर्वश्रेष्ठ उपहार है जिनका मनुष्य जीवन में दान करना परमश्रेष्ठ है।
इनकी पूर्ण रक्षा कीजिए ताकि ये अपनी रक्षा कर सकें।
Eyes are God's most precious gift to man kind and eye donation is the most noble deed.
Take full care of them so that they can take care of you.



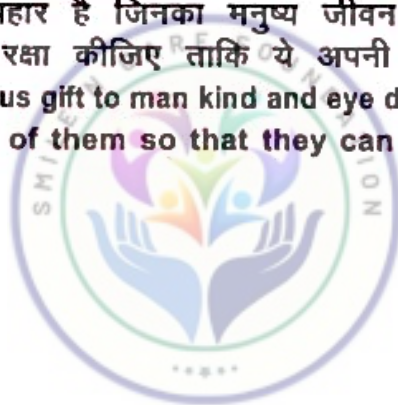

ब. रो. वि. कार्ड O.P.D. Card

डा. राजेन्द्र प्रसाद नेत्र विज्ञान केन्द्र
अ. भा. आयु. सं., नई दिल्ली 110029

Dr. Rajendra Prasad Centre for Ophthalmic Sciences
A.I.I.M.S., New Delhi-110029

यू.एच.आई.डी. संख्या
UHID No.

दृष्टि



आयुष्य विभाग

अनुभाग व दिन
Section and Day VI
बुधवार व शनिवार
Wednesday & Saturday

कमरा नंबर
Cabin No.

आचार्य राधिका टंडन का एकक
Prof. Radhika Tandon's Unit

रोगी का नाम Name of the Patient	पुत्र/पुत्री/पत्नी S/D/W	लिंग Sex	आयु Age	पता Address
Ayansh				

दिनांक DATE	निदान DIAGNOSIS
----------------	--------------------

उपचार Treatment

28/6/22

H/O FTNVD

3.5 kg

H/O NVD stay

for under 100

(under given)
no stalk /
calcification /
mass lesion
seen

Dr. Radhika Tandon

Case seen by Dr. Prank

(R) WNL

(L) Leucocoria

2 PAS + post

? coloboma synchysis

? PHPV

? RB

? Healed Unit

(L) granular
adhesion

Repeat USG for
Stalk

2 A / 20 mm

कृपया इस कार्ड को सुरक्षित रखें तथा अस्पताल में दिखाने के समय हर वक्त साथ लायें।

Kindly keep this Card safely and bring it on your follow-up visits.

1. धूम्रपान निषेध 2. कूड़ा कंस्टेंट केवल कूड़ेदान में ही डालें 3. थूकिये नहीं

1. No Smoking

2. Use Dustbin

3. No Spitting

20 Calcification



ECHOCARDIOGRAPHY REPORT

DEPARTMENT OF CARDIOLOGY, CARDIOTHORACIC CENTRE
ALL INDIA INSTITUTE OF MEDICAL SCIENCES, NEW DELHI-110029

Echocardiography report (continued) — 2)

NAME Agarwal AGE 60 SEX M DATE 11/6/25
ECHO NO 13187 CV NO. 1075313 C.R. No. 6705
HEIGHT 170 cm WEIGHT 70 Kg BSA 1.75 m² ref. Physician Dr. S

Referring Diagnosis

Quality of Imaging Poor/Adequate/Good Done by Dr. Shal Checked by Dr. _____

MITRAL VALVE

Morphology AML Normal/Thickening/Calcification/Flutter/Vegetation/Prolapse/SAM/Doming
PML Normal/Thickening/Calcification/Prolapse/Paradoxical motion/Fixed.
Subvalvular deformity present/Absent Score _____
Doppler Normal/Abnormal
Mitral stenosis Present/Absent RR Interval _____ msec
EDG _____ mmHg MDG _____ mmHg MVA _____ cm²
Mitral regurgitation Absent/Trivial/Mild/Moderate/Severe

TRICUSPID VALVE

Morphology Normal/Atresia/Thickening/Calcification/Prolapse/Vegetation/Doming
Doppler Normal/Abnormal
Tricuspid stenosis Present/Absent RR Interval _____ msec
EDG _____ mmHg MDG _____ mmHg
Tricuspid regurgitation Absent/Trivial/Mild/Moderate/Severe Fragmented Signals
Velocity _____ m/sec Pred. RSV-P-RAP+ _____ mmHg

PULMONARY VALVE

Morphology Normal/Atresia/Thickening/Doming/Vegetation
Doppler Normal/Abnormal
Pulmonary stenosis Present/Absent Level _____
PSG _____ mmHg Pulmonary annulus _____ mm
Pulmonary Regurgitation Present/Absent
Early diastolic gradient _____ mmHg End Diastolic gradient _____ mmHg

AORTIC VALVE

Morphology Normal/Thickening/Calcification/Rstricted opening/Flutter/Vegetation No. of cusps 1/2/3/4
Doppler Normal/Abnormal
Aortic stenosis Present/Absent Level _____
PSG _____ mmHg Aortic annulus _____ mm
Aortic regurgitation Absent/Trivial/Mild/Moderate/Severe

Measurements

	Normal Values		Normal Values
Aorta	(21-22 mm/m ²)	LA es	(21-22 mm/m ²)
LV es	(16-19 mm/m ²)	LV ed	(19-32 mm/m ²)
IVS ed	(0.6-10 mm)	PW(LV)ed	(07-11mm)
RV ed	(4-14mm/m ²)	RV Anterior Wall	(Upto 5mm)
EF	(62-80%)		
IVS Motion	Normal/Plat/Paradoxical		
IAS			

CHAMBERS

	Normal/Enlarged/Clear/Thrombus/Hypertrophy
LV	Contraction Normal/Reduced
LA	Normal/Enlarged/Clear/Thrombus
RA	Normal/Enlarged/Clear/Thrombus
RV	Normal/Enlarged/Clear/Thrombus

PERICARDIUM

Normal/Thickened/Calcification/Effusion.

REMARKS

Used TA / P / RV / LA - 20/5
- Patent PNBTS - A 20/5
- Confluent PAs - 5mm each
- Large VSD

TEE

- No VSD, trivial TR
- No LV function

DIAGNOSIS

No VSD / IE

Final impression

Shal
Resident

Consultant



Adv:-

- Option of parents' CMA discussed
- Early stimulation.
- Fetal Echo → Red Cardio - Room 61 - CNS-URGENT
- ✓ Fetal MRI for Coagenesis, schizencephaly
- Counselled about variable expression and incomplete penetrance of chr 17q11.2 duplication & no inheritance explained
- Option of prenatal testing - inability to ascertain phenotype in fetus if variant identified - explained.
- wants to discuss to get back by Friday (12/9/15)

Mother,

- 2 wks now.
- level II usg - (21/8/15) (N)
- Quad screen: LR.

Monica

Fetal
Echo

10/10/15

3pm





DEPARTMENT OF RADIO-DIAGNOSIS
ALL INDIA INSTITUTE OF MEDICAL SCIENCES (AIIMS)
New Delhi

Patient Name: AYANSH

Sex: M

Age: 1Y

UHID: 107531360

Report State: Provisional

OPD / Ward:

EXAMINATION DESCRIPTION:

PERFORMED ON: 2025-07-02 CR No:

Report:-

MRI BRAIN

Clinical details:

C/O global developmental delay with microcephaly and cyanotic CHD.

Normal vaginal delivery/ cried at birth/ No oxygen required/ developed cyanosis on 6th day.

Protocol:

Axial: T1, T2, FLAIR, DWI, SWI, T1 IR

Sag: T2

Cor: T2

Findings:

Diffuse cerebral atrophy is seen with delayed myelination and diffuse corpus callosal thinning.

Rest of the cerebral hemispheres show normal signal intensity and gray-white mater differentiation.

Both lateral ventricles and third ventricle is normal in size.

Brainstem and cerebellar hemispheres are showing normal MR morphology, signal intensity and outline.

Fourth ventricle is normal in size and midline in position.

Basal cisterns are normally visualized.

No midline shift is seen.

Sella is normal in size.

Impression:

Diffuse cerebral atrophy with delayed myelination and diffuse corpus callosal thinning. ? Hypoxic ischemic encephalopathy sequelae.

Report Status: Verified:Manjunath



Past

- H/o Symptomatic CHD & LGS & Shock (resolved) - Dr of life.
- 2 H/o seizures during admission @ 1.5m of age. no further episodes.

2D Ech

- CCHD ↓ Sp large malaligned pm VSD
- Long segment Pul Atresia

↓

Lt modified BT shunt - 11/4/25.

Plan

- ECG & USG KUB.
- Eye evaluation - Rpe.
- Hearing evaluation -
- MRI Brain.
- To plan for further testing & reports.

} kindly give early appointments as mother is already pregnant.

Database

- GDD & microcephaly
- vision abnormality.
- CCHD
- FTT.

Dr. Ashwini Mallad
Dr. ASHWINI MALLAD
Senior Resident
Dept. of Medical Genetics
AIIMS, New Delhi-110029

17/6/25

- Sedation will be given tomorrow morning @ 8am.
- ↓
- Kindly give appointment timing for tomorrow.

2/7/25

MRI Brain done ↓ sedation from MCB Daycare. Uneventful.

Observed in MCBDC post MRI. Vitals stable at the time of discharge.

HR = 118/min

RR = 35/min.

SpO₂ = 94% on RA.

CRT dec: +/+.

Dr. Deula
Dr. Deula
(SR, Daycare)

To meet
Dr. Deula / Dr. Anant

↓

- Daycare, MCB Block
on 17/6/25 @ 8am.

Dr. Ashwini Mallad
Dr. ASHWINI MALLAD
Senior Resident
Dept. of Medical Genetics
AIIMS, New Delhi-110029



दिनांक - Date

उपचार - Treatment



Adv

① No need a for shield

② To consider for C cals x after VER

③ TORCH Profile

②7
Main build

①24 VER

जूनियर डॉक्टर, Junior Resident
डॉ. राजेंद्र प्रसाद नेत्र विज्ञान केंद्र
Dr. R.P. Centre for Ophthalmic Sciences

22/8/025
123 9:30A

नेत्र ईश्वरीय सर्वश्रेष्ठ उपहार है जिनका मनुष्य जीवन में दान करना परमश्रेष्ठ है।

इनकी पूर्ण रक्षा कीजिए ताकि ये आपकी रक्षा कर सकें।

Eyes are God's most precious gift to man kind and eye donation is the most noble deed.

Take full care of them so that they can take care of you.



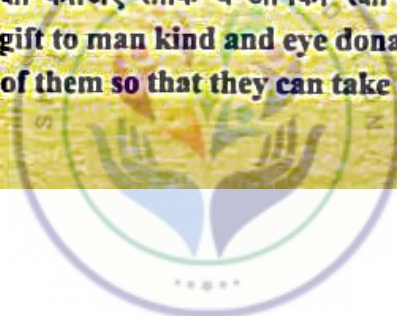

ब० रो० वि० कार्ड
O.P.D. Card

डा० राजेन्द्र प्रसाद नेत्र विज्ञान केन्द्र
अ० भा० आयु० सं०, नई दिल्ली - 110029



अनुभाग व दिन
Section and Day **II**
बुधवार व शनिवार
Wednesday & Saturday

कमरा नंबर
Cabin No.

R. P. Centre (Eye Centre)

UNIT: 108412946
Dept. No.: 20250050073843
Clinic No.: 2025 UC/456
AYANSH
S/O: Anandhesh Kumar

Date: 03/07/2023

Uves-Dr. SR/JB UC VI-
R.20

Unit-II

Room No.: 20

Address: VILL GAUR MADHUKARSHAPUR, UTTAR PRADESH, INDIA
Mobile: 8140960185



P. R. G.

एकक

आयु
Age

पता
Address

DATE

DIAGNOSIS

उपचार Treatment

cls/B De Rohan M Uves June 10-2

VA < follows light
Resist occlusion

BE Nystagmus ⊕

AB < WNL
BS ⊕ 2 partially absorbed cataract

USC ⊕ - grey, anechoic

Ⓛ No Feline Uveitis

Ⓡ Sheath of a vessel along sup^r arcade
Dec Macula ⊕

कृपया इस कार्ड को सुरक्षित रखें तथा अस्पताल में दिखाने के समय हर वक्त साथ लायें।

Kindly keep this Card safely and bring it on your follow-up visits.

- धूम्रपान निषेध 1. No Smoking
- कूड़ा कर्कट केवल कूड़ेदान में ही डालें 2. Use Dustbin
- थूकिये नहीं 3. No Spitting

दिनांक - Date

उपचार - Treatment

28 JUN 2025

② - Pundit
Dizi
a. Rigveda
eabrit
7 PIPV
Mohi
Cron. durg-e Pm)
gaur
aur
vileogi)

② Lens Jace
As. marks on

① Anterior PPM
absorbed lens
? waseki repulse / ? PFV regular

Adv ① Dr Pranish nam's opm for ① Cataract

नेत्र ईश्वरीय सर्वश्रेष्ठ उपहार है जिनका मनुष्य जीवन में दान करना परमश्रेष्ठ है।
इनकी पूर्ण रक्षा कीजिए ताकि ये आपकी रक्षा कर सकें।

Eyes are God's most precious gift to man kind and eye donation is the most noble deed.

Take full care of them so that they can take care of you.



Cardiac Radiologist: Dr. Neeraj Kumar / Dr. Aprateem Mukherjee

OPERATION: DATE: 01/4/2025

MIDLINE RIGHT MODIFIED BT SHUNT (4MM EPTFE GRAFT BETWEEN INNOMINATE ARTERY TO RPA)

OPERATIVE FINDINGS:

STERNUM NL- THYMUS DISSECTED- PERICARDIUM NL, B/L PLEURA INTACT- PERICARDIUM CLOSED TILL GREAT VESSELS- DRAIN - MEDIASTINAL DRAIN / PW : NIL
LPA MILD STENOSIS LESS THAN 50% AT SITE OF INSERTION OF PDA, LUMEN WAS VISIBLY MORE THAN 50%
HENCE LPA PLASTY WAS ABANDONED.

OPERATIVE NOTES:

MIDLINE STERNOTOMY- THYMIC FAT DISSECTED- INNOMINATE VEIN IDENTIFIED- HALF MIDLINE PERICARDIOTOMY- PERICARDIAL STAYS-AORTA AND MPA DISSECTED -MPA .LPA RPA LOOPED-INNOMINATE ARTERY AND RPA MARKED WITH STAYS FOR ANASTOMOSIS SITE- INNOMINATE ARTERY BASE CLAMPED - 4 MM EPTFE GRAFT TAKEN ALIGNED AND GRAFT ANASTOMOSED TO INNOMINATE ARTERY, GRAFT DEAIRED AND CLAMPED - RPA CLAMPED AND RPA END OF THE GRAFT ANASTOMOSED - DEAIRING DONE -HEMOSTASIS ACHIEVED - DRAIN PLACED-ROUTINE STERNAL AND SKIN CLOSURE DONE.

POSTOPERATIVE COURSE :

2D ECHO (2/4/24): SHUNT FLOW :NL, BRANCH PA FLOW NOT CLEAR, GIVEN FN NL, NO PE/CLOT/VEG

DISCHARGE MEDICATIONS:

TO BE CONTINUED

TO BE STOPPED AFTER 5 DAYS

- 1) P. ECOSPIRIN 25mg OD
- 2) P. ENAS 0.2cm OD
- 3) SYF FURPED 0.2cm OD
- 4) SYF VIT D3 1000 IU OD

P. LANZOL 1R OD

INSTRUCTIONS:

- FLUID RESTRICTION (NO FLUID RESTRICTION) IN 24 HOURS. (STRICTLY AVOID MILK BASED FEEDS)
- FOLLOW DIET RESTRICTIONS
- REPORT IMMEDIATELY IF: FEVER MORE THAN 2 DAYS, BLEEDING/ DISCHARGE FROM WOUND, DECREASED URINE OUTPUT, WORSENING OF SYMPTOMS, SHORTNESS OF BREATH, GIDDINESS, INTENSE HEADACHE, BLACKOUTS
- VISIT OPD AT ONE WEEK, ONE MONTH, THREE MONTHS, SIX MONTHS, ONE YEAR AND YEARLY
- FOLLOW UP IN CTVS OPD NO.3; ON MONDAY, WEDNESDAY, FRIDAY 2PM AFTER 7 DAYS WITH CXR, ECG
- IN CASE OF EMERGENCY PLEASE CONTACT THE NEAREST HOSPITAL/ AIIMS EMERGENCY

CONSULTANT: DR. PRADEEP R.

Dr. Deepak Suresh Kumar
Sr. CTVS (MCH)
Dept. of Cardiothoracic & Vascular Surgery
AIIMS, New Delhi-110029
Reg No. 116188

GTIN 05037881105369

REF 736016

16mm

60cm

SN 2003347284

LOT 25655385-6626

2026-12-31

GTIN 05037881105321

REF 736008

8mm

60cm

SN 2003426293

LOT 25892282-7201

2027-07-31



736008-G

Manufactured by - VASCUTER LTD
A TERUMO COMPANY
Nishinomiya, Hyogo
Japan
PMA 910967

Gelweave™
Gelatin Impregnated
Woven Vascular Prosthetics



Manufactured by - VASCUTER LTD
A TERUMO COMPANY
Nishinomiya, Hyogo
Japan
PMA 910967

Gelweave™
Gelatin Impregnated
Woven Vascular Prosthetics



भारतीय विशिष्ट पहचान प्राधिकरण

Unique Identification Authority of India



पता:

D/O: पन्ना लाल, गड़खरा, गरखरा, गड़खड़ा, वाराणसी,
उत्तर प्रदेश - 221208

Address:

D/O: Panna Lal, garakhara, Garkhara, PO:
Garkhara, DIST: Varanasi,
Uttar Pradesh - 221208

Details as on: 13/09/2024



3633 9937 9510

VID : 9140 8559 1041 2700



1947



help@uidai.gov.in



www.uidai.gov.in





भारत सरकार

Government of India



Aadhaar no. issued: 12/11/2014



कु पूनम कुमारी

Km Poonam Kumari

जन्म तिथि/DOB: 15/04/1997

महिला/ FEMALE

आधार पहचान का प्रमाण है, नागरिकता या जन्मतियि का नहीं।

इसका उपयोग पहचान, मतदान, प्रमाणीकरण, या क्यूआर कोड/ ऑफलाइन XML के माध्यम से किया जाना चाहिए।

Aadhaar is proof of identity, not of citizenship
or date of birth. It should be used with verification (online
authentication or scanning of QR code / offline XML).

3633 9937 9510

मेरा आधार, मेरी पहचान





SMILE N CARE FOUNDATION

"TOGETHER WE CARE, TOGETHER WE SMILE"

REG NO- 2025/41V/557
PAN NO- ABLTS3460N
Unique ID: DL/2025/0572597
www.smilencare.org
info@smilencare.org

सेवा में,

श्रीमान अध्यक्ष जी
अध्यक्ष बोर्ड ऑफ ट्रस्टी
स्माइल एन. केयर ट्रस्ट
मायूर - विहार, फेज-1, दिल्ली

विषय - आपरेशन के लिए सहायता हेतु
महोदय,

मैं अवधेश कुमार जो पाँचू राम, गौरा, वाराणसी, उत्तर प्रदेश में निवास करता हूँ तथा मजदूरी कर अपने परिवार का पालन पोषण करता हूँ। मेरा 1 साल 6 महीने का बेटा अर्धांश जिसके दिल में दो छेद हैं, उसे कानों से सुनाई नहीं होता है तथा बाएँ ओर से देख नहीं सकता। मेरे बेटे का इलाज एम्स हारस्पिटल में चल रहा है। डॉक्टर ने आपरेशन के लिए बताया है जिसका खर्च 3,50,000 है।

मैं एक गरीब परिवार से हूँ, मजदूरी करके धर चलाता हूँ। मेरे पास अपने बच्चे के आपरेशन के लिए पैसे नहीं हैं।

आपसे हाथ जोड़कर प्रार्थना करता हूँ, मुझे सहायता देकर मेरे बच्चे की जान बचाने की कृपा करें।

Awadhesh Kumar

प्रार्थी

अवधेश कुमार
510- पाँचू राम
गौरा, वाराणसी

For: SMILE N CARE FOUNDATION

Authorised Signatory

Registered Address: B84, Shashi garden, Mayur Vihar Phase I Delhi 110091

Contact: 9717324650 / 8468066051





भारत सरकार
Government of India



Download Date: 15/07/2020



अवधेश कुमार
Awadhesh Kumar
जन्म तिथि/DOB: 01/07/1990
पुरुष/ MALE

Issue Date: 21/01/2015

8230 8517 0915

VID : 9184 8121 1564 9834

मेरा **आधार**, मेरी पहचान





भारतीय विशिष्ट पहचान प्राधिकरण

Unique Identification Authority of India



पता:

आत्मज: पांचू राम, गौरा, वाराणसी,
उत्तर प्रदेश - 221307

Address:

S/O: Panchu Ram, Gaur, Varanasi,
Uttar Pradesh - 221307



8230 8517 0915

VID : 9184 8121 1564 9834



1947



help@uidai.gov.in



www.uidai.gov.in

